CONTINUING MEDICAL EDUCATION ΣΥΝΕΧΙΖΟΜΕΝΗ ΙΑΤΡΙΚΗ ΕΚΠΑΙΔΕΥΣΗ

Hematology Quiz – Case 62

In May 2021, a 71-year-old man presented to the emergency department with a 2-month history of progressive fatigue, fever, nocturnal diaphoresis, and weight loss. Twelve years previously, he had received a diagnosis of immunoglobulin heavy-chain variable region (IGHV)-mutated chronic lymphocytic leukemia (CLL). During the next years he was well but in April, 2015, disease progression occurred and he was treated with fludarabine, cyclophosphamide, and rituximab (FCR) chemoimmunotherapy for 5 cycles. Disease reappeared in December 2018, with generalized lymphadenopathy, splenomegaly, and anemia. In February 2019, he began treatment with ibrutinib. Fluorescence *in situ* hybridization (FISH) analysis was negative for deletion of chromosome 17p13 and 11q22.3.

Physical examination revealed left supraclavicular lymphadenopathy measuring 10×6 cm (fig. 1) and slight splenomegaly. Laboratory tests revealed a white-cell count of 13×10^{9} /L (50%

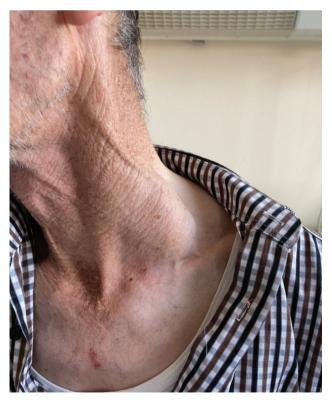

Figure 1

ARCHIVES OF HELLENIC MEDICINE 2022, 39(3):430–432 ΑΡΧΕΙΑ ΕΛΛΗΝΙΚΗΣ ΙΑΤΡΙΚΗΣ 2022, 39(3):430–432

C. Misidou, G. Vrachiolias, I. Stamatiou, C. Roubakis, A.S. Damadoglou, E. Mpogatsa, G. Melissinidis, A. Pentidou, M. Papoutselis, Z. Bezirgiannidou, I. Kotsianidis, E. Spanoudakis, **K.** Liapis Department of Hematology, University Hospital of Alexandroupolis, Democritus University of Thrace, Alexandroupolis,

neutrophils, 47% lymphocytes, 3% monocytes), hemoglobin concentration 11.4 g/L, platelet count 80×10⁹/L, C-reactive protein 8.13 mg/dL (0-5), and lactate dehydrogenase 290 U/L (120-246). Renal and liver function tests were normal. A peripheral-blood smear disclosed small lymphocytes with clumped chromatin and smudge cells. Broad spectrum antibiotics were started empirically but no improvement was seen. Cultures of blood, urine, and sputum, a PCR of the peripheral blood for cytomegalovirus, and a tuberculin skin test were negative. The peripheral-blood Epstein-Barr virus (EBV) DNA viral load was 50 copies/mL. Needle aspiration of the left supraclavicular lymph node yielded abundantly cellular aspirate smears comprised of small and medium sized lymphocytes, neutrophils and histiocytes (fig. 2) admixed with giant mononuclear (fig. 3), binucleated (figures 4 and 5), or multinucleated (fig. 6) neoplastic cells with huge nucleoli, coarsely reticulated chromatin, and pale cytoplasm.

Greece

Comment

The morphologic characteristics of the giant cells in the lymph node aspirates were typical of Hodgkin and Reed-Sternberg cells. The clinical presentation of rapidly growing asymmetric lymphadenopathy and prominent systemic symptoms in a patient with CLL, combined with the presence of cells with this morphologic pattern, is highly suggestive of the Hodgkin's lymphoma variant of Richter's transformation (HVRT). This diagnosis was confirmed through biopsy

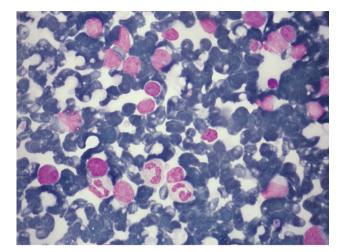

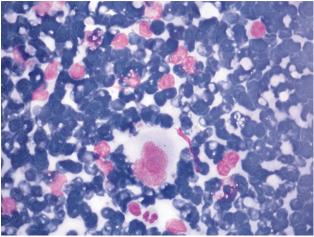

Figure 5

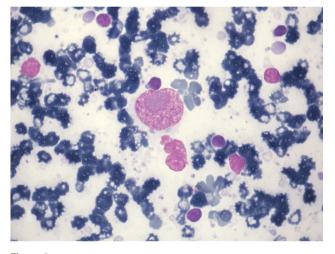

Figure 3

Figure 2

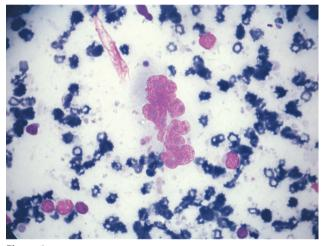

Figure 6

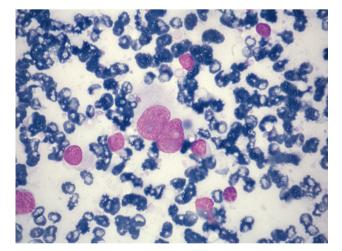

Figure 4

of a left supraclavicular lymph node which revealed distortion of the normal architecture by abnormal tissue consisting of numerous T-lymphocytes, histiocytes, fibrous tissue, and scattered Hodgkin and Reed-Sternberg cells (CD30+, CD15+, PAX5+). The Reed-Sternberg cells and their variants were positive for EBV (EBER+). Patchy infiltration with CLL was also noted. A bone-marrow biopsy revealed 20% involvement with CLL; features of Hodgkin's lymphoma or diffuse large B-cell lymphoma (DLBCL) were not seen.

Richter's transformation is a syndrome in which the activated B-cell (ABC) subtype of DLBCL (90–95% of cases), or in rare cases classic Hodgkin's lymphoma (5–10% of cases), arises in a patient with CLL. It was first described in 1928 by Maurice Richter who reported a case of "reticular cell sarcoma of the lymph nodes" in a 46-year-old man with lymphatic leukemia. Richter's transformation occurs in approximately 2–10% of patients with CLL with an annual transformation rate of 0.5–1% and is most likely to develop

2–4 years after the diagnosis of CLL, although it may occur at any time during a patient's disease course. The median time to HVRT is 6.2 years since diagnosis. Most patients with HVRT (78–80%) have heavily pre-treated CLL. The incidence of Richter's syndrome has not decreased in the era of novel agents.

Two types of HVRT in CLL have been described in the literature. In type 1 HVRST, the Reed-Sternberg cells are found within a background of CLL cells. It has been postulated that most cases of type 1 HVRT are directly clonally related to the underlying CLL. Type 2 HVRT is similar to classic Hodgkin's lymphoma, in which the neoplastic Reed-Sternberg cells are surrounded by a variable mixture of mature non-neoplastic inflammatory cells such as T-cells, neutrophils, plasma cells, and histiocytes, as in our patient. The two types have similar survival rates and treatment. Most cases of HVRT (67–76%) are positive for latent EBV infection. Median survival for HVRT is 39.5 months, with about a third of the patients being alive at 5 years of follow-up. In contrast, transformation to DLBCL is usually associated with poor median overall survival (6–8 months).

HVRT is treated similar to de novo classic Hodgkin's lymphoma. ABVD (adriamycin, bleomycin, vinblastine, and dacarbazine) is the most commonly used chemotherapy regimen. CVPP (cyclophosphamide, vinblastine, procarbazine, and prednisolone) is useful for older patients and patients with compromised cardiac function. More recently, the combination of bendamustine-brentuximab vedotin has emerged as a promising strategy to treat HVRT in patients with CLL without chromosome 17/17p deletion. Treatment with ABVD resulted in rapid clinical improvement in our patient.

References

1. RICHTER MN. Generalized reticular cell sarcoma of lymph nodes associated with lymphatic leukemia. *Am J Pathol* 1928, 4:285–292

- 2. ROBERTSON LE, PUGH W, O'BRIEN S, KANTARJIAN H, HIRSCH-GINS-BERG C, CORK A ET AL. Richter's syndrome: A report on 39 patients. *J Clin Oncol* 1993, 11:1985–1989
- 3. TSIMBERIDOU AM, KEATING MJ. Richter syndrome: Biology, incidence, and therapeutic strategies. *Cancer* 2005, 103:216–228
- 4. TSIMBERIDOU AM, O'BRIEN S, KANTARJIAN HM, KOLLER C, HAGEMEIS-TER FB, FAYAD L ET AL. Hodgkin transformation of chronic lymphocytic leukemia: The M. D. Anderson Cancer Center experience. *Cancer* 2006, 107:1294–1302
- ROSSI D, CERRI M, CAPELLO D, DEAMBROGI C, ROSSI FM, ZUCCHETTO A ET AL. Biological and clinical risk factors of chronic lymphocytic leukaemia transformation to Richter syndrome. *Br J Haematol* 2008,142:202–215
- BOCKORNY B, CODREANU I, DASANU CA. Hodgkin lymphoma as Richter transformation in chronic lymphocytic leukaemia: A retrospective analysis of world literature. *Br J Haematol* 2012, 156:50–66
- 7. XIAO W, CHEN WW, SORBARA L, DAVIES-HILL T, PITTALUGA S, RAFFELD MET AL. Hodgkin lymphoma variant of Richter transformation: Morphology, Epstein-Barr virus status, clonality, and survival analysis-with comparison to Hodgkin-like lesion. *Hum Pathol* 2016, 55:108–116
- 8. KHAN M, SIDDIQI R, THOMPSON PA. Approach to Richter transformation of chronic lymphocytic leukemia in the era of novel therapies. *Ann Hematol* 2018, 97:1–15
- 9. PETRACKOVA A, TURCSANYI P, PAPAJIK T, KRIEGOVA E. Revisiting Richter transformation in the era of novel CLL agents. *Blood Rev* 2021, 49:100824
- 10. PARIKH SA, KAY NE, SHANAFELTTD. How we treat Richter syndrome. *Blood* 2014, 123:1647–1657

Corresponding author:

C. Misidou, Department of Hematology, University Hospital of Alexandroupolis, Dragana, 681 00 Alexandroupolis, Greece e-mail: xmisidou@yahoo.gr