CONTINUING MEDICAL EDUCATION ΣΥΝΕΧΙΖΟΜΕΝΗ ΙΑΤΡΙΚΗ ΕΚΠΑΙΔΕΥΣΗ

Hematology-Cell Morphology – Case 8

(A)

Size $12-20 \, \mu m$, nuclear-cytoplasmic (N/C) ratio approximately 1.5 to 2:1, nucleus with a fine chromatin appearance, 1-2 well visible nucleoli and hyperbasophilic cytoplasm containing few granules (figures 1 to 5, 7, 9, 10).

(B)

Size 12–18 µm, with a large lobulated or kidney shaped nucleus, N/C ratio approximately 2:1, with fine chromatin network, containing no nucleolus and with abundant gray-blue cytoplasm containing fine granulation (figures 6 to 10).

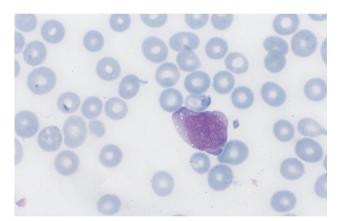

Figure 1

APXEIA ΕΛΛΗΝΙΚΗΣ ΙΑΤΡΙΚΗΣ 2020, 37(6):846–848

J.V. Asimakopoulos,

ARCHIVES OF HELLENIC MEDICINE 2020, 37(6):846-848

L. Papageorgiou, P.M. Arapaki,

C. Chatzidimitriou,

M. Belia,

E. Konstantinou,

D. Galopoulos,

J. Drandakis,

A. Machairas,

A. Kopsaftopoulou,

A. Georgopoulou,

A. Karapaschalidis,

I. Vasilopoulos,

A. Piperidou,

F. Panitsas,

K. Benekou,

E. Sinni,

M.P. Siakantaris,

P. Tsaftaridis,

E. Plata,

T.P. Vassilakopoulos,

M.K. Angelopoulou,

K. Konstantopoulos,

J. Meletis

Hematology Department and Bone Marrow Transplantation Unit, National and Kapodistrian University of Athens, School of Medicine, "Laikon" General Hospital, Athens, Greece

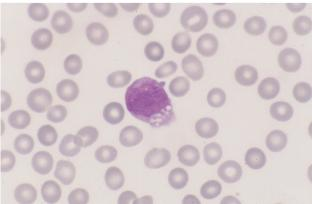



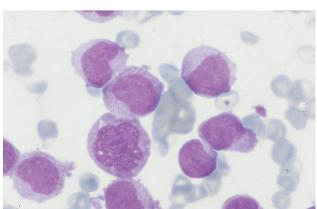

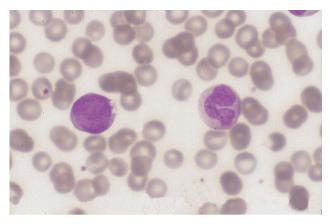

Figure 4 Figure 7

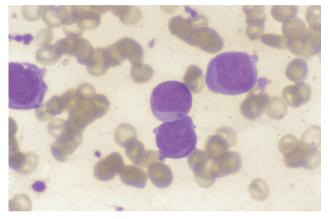

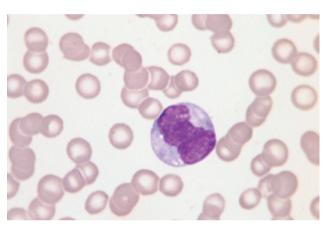

Figure 5 Figure 8

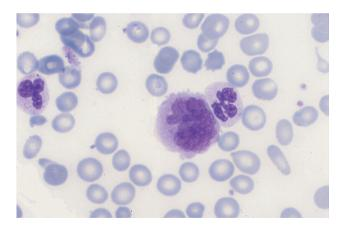

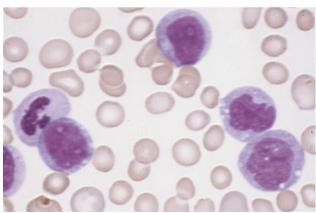

Figure 6

Figure 9

(C)

Size 15–30 μm with a round, lobated or kidney-like nucleus, with pale chromatin arranged in fine strands and well defined margins of light gray-blue cytoplasm containing light purple staining azurophilic granules and sometimes vacuole formation (figures 11 to 15).

Numbers in the peripheral blood are 0.2–0.8×10°/L, and in the bone marrow they consist approximately of 1.6–4.3% of myeloid cells. After peripheral blood circulation for about three days it migrates in the different tissues where it stays for a long time continuing its function as a macrophage.

J.V. ASIMAKOPOULOS et al

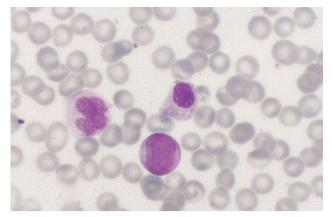

Figure 10 Figure 13

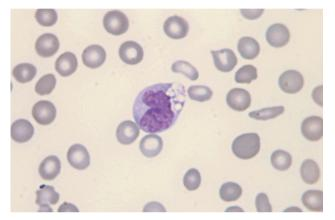

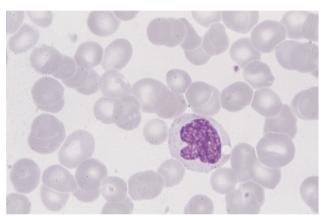

Figure 11 Figure 14

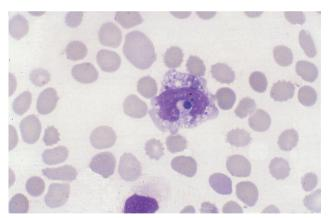

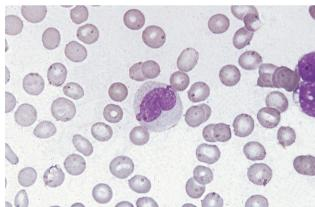

Figure 12 Figure 15

References

1. MELETIS J. *Atlas of hematology*. 3rd ed. Nireas Publ Inc, Athens, 2009:35–46

Corresponding author:

J. Meletis, Hematology Department and Bone Marrow Transplantation Unit, National and Kapodistrian University of Athens, School of Medicine, "Laikon" General Hospital, Athens, Greece e-mail: imeletis@med.uoa.gr

Cell type: (A) Monoblast; (B) promonocyte; (C) monocyte